



International Journal of PharmTech Research

www.sphinxsai.com

CODEN (USA): IJPRIF, ISSN: 0974-4304 Vol.7, No.2, pp 339-343, 2014-2015

Role of Histamin 1 Receptor as Risk Factorfor Hypertrophic **Concha Caused by Allergic Rhinitisimmunohistochemistrily**

¹Indra Zachreini, ²Suprihati, ³Muhammad Nadjib Dahlan Lubis and ⁴Adi Koesoema Aman

¹ENT-HNS Departement Malikussaleh University, Lhokseumawe, Aceh, Indonesia ²ENT-HNS Departement Diponegoro University, Semarang, Jawa Tengah, Indonesia ³Anatomi PhatologicDepartement Sumatera Utara University, Medan, Indonesia ⁴Clinic Phatologic Sumatera Utara University, Medan Indonesia

Abstract: Background: Allergic rhinitis and non allergic rhinitis can caused hypertrophic concha especially in inferior turbinate. Main complain of hypertrophic concha is nasal obstruction which caused to decrease of quality of live. Until now, there has not been any study about role of histamine 1 receptor as risk factor hypertrophic concha caused of allergic rhinitis by immunohistochemistry. Methods: This research was analytical observational by case control study on the sample which include inclusion criteria. Histamine 1 receptor be examined by immunohistochemistry with negative and positive value. Result: From this research, there is correlation between postive value at H1 receptor with hypertrophic concha caused by allergic rhinitis, which p:0,001; OR:30and 95% CI = 5,833-154,29. It mean is H1 receptor with positive valueat allergic rhinitis have more than H1 receptor with negative value. Keywords: Histamine 1 receptor, Hypertrophic concha, Allergic Rhinitis, Immunohistochemistry.

Background:

Although hypertropic concha is not life threatening disease but this condition often disturb quality of life and become financial burden for the patients.¹It's often found in allergic rhinitis and non allergic rhinitis patients, which most symptom is nasal obstruction.² Prevalence rate is high. In US and Europe, the prevalence rate of hypertrphic concha about 10-25%.³ Hypertrophic concha phatogenesis is resulted the change of airway connective tissue, called airway remodelling. Both caused allergic rhinitis and non allergic rhinitis.⁴

Histamine is mediator which main role in allergic rhinitis and non allergic rhinitis and influence the other mediator.⁵ Role of histamine is especially in rapid phase allergic rhinitis. Histamine 1 receptor expression found in vascular endothelial can increase vascular permeability and may cause swelling of tissue and nasal airway resistance. Exposure of chronic allergic inflamation can caused to change stucture of tissue including thickening epithelium, hypertrophic of goblet cell and neovascularitation.⁶ However, research on the role of histamine as angiogenic risk and etiologic risk of hypertrophic concha in allergic rhinitis, has never been conducted.

Sample and Methods

This research is analitic observations studyby case control design. Samples criteria included hypertrophic concha ensured by anamnesis found permanent nasal obstruction, physical examination found enlargement of inferior turbinate had ecceeded partial nasal cavity (B classification from Yanez),

rhinomanometry examination by Rhynometri Gama IV equiptment with ratio of expiration pressure more than 1,33 mmHg and hitophatologic examination found thickening of basal membrane, enlargement of goblet cell, cystic degeneration of gland, increased count of eosinophilic cell and swelling of stroma in case and control group.

Hypertrophic concha caused by allergic rhinitis with criteria of moderate to severe degree persistent (WHO ARIA 2008 criteria), during anamnesis, it was found that allergic for house dust mite with conformed by skin prick test, used Alystic prick Hypens Pharma production, specific IgE examination for house dust mite by chemilunescent immunoassay technic which used Immulite 2000 systems (Siemen, USA) and histophatologic examination on case group. Hypertrophic concha patient caused by non allergic rhiniis, at ananmnesis not found allergic for house dust mite which conform by skin prick test, specific IgE for house dust mite, and histophatology examination for control group. Exclusion criteria at this research is patients using nasal decongestion drug. Patients by rhinomanometry found diferent value more than 0,05 mmHg after taking decongestive nasal drops. Pregnant woman and hypertrophic concha tissue broke so it can't be examined.

Histamine 1 receptor examined by immunohistochemistry useing Histamine1 receptor primary antibody (RbpAb, ab 140815, Abcam, Hampshire, UK). It was examined by anatomic pathologies from Medical Faculty Sumatera Utara University and Indonesia University, using image J software. Immunohistochemistry result consist of 0,+1,+2 and +3. This value converted became negative (-) value if 0 and +1 score and positive(+) value if +2 and +3 score.

Result

This research found 58 hypertrophic concha patients consist of hypertrophic concha; 29 caused by allergic rhinitis and 29 caused by non allergic rhinitis.

Characteristic of hypertrophic concha based on etiologi at table 1 and 2.

Table 1 Hypertrophic concha based on sex

	Allergic Rhinitis		Non Allergic Rhinitis		
	n	%	n	%	
Men	4	13,8	3	10,3	
Woman	25	86,2	26	89,7	
Totaly	29	100	29	100	

At this table, both hypertrophic concha caused allergic rhinitis nor non allergic rhinitis more woman than men.

Tabel 2 Hypertrophic concha based on age group

	Allergic Rhinitis		Non All	ergic Rhinitis	
	<u></u> n	%	n	%o	
15 - 24	25	86,2	19	65,5	
25 - 34	3	10,3	8	27,5	
> 35	1	3,5	2	7,0	
Totaly	29	100	29	100	

Based on age group, the most age group were 15-24 years old, both in hypertrophic concha caused allergic rhinitis nor non allergic rhinitis.

The result immunohistochemistry examination

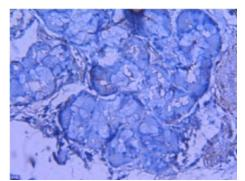

Sample No. 121940 IHC H1Receptor, NAR +1

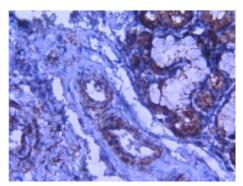

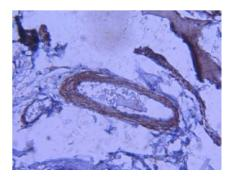

Sample No. 13027 IHC H1 Receptor RA +2

Sample No. 121498 IHC H1 Receptor, RA +3

Inferensial Analysis

	Hypertroph Allergic Rhinitis		nic Concha Non Allergic Rhinitis		OR	<i>p</i> value	95% CI	
	n	%	n	%				
H1 receptor (+)	27	75,0	9	25,0	30	0,0001/<	5,833	154,29
H1 receptor (-)	2	9,1	20	90,9		0,0001	5,055	154,29
Totaly	29		29					

Table 3 Immunohistochemistry result of Histamine 1 receptor in hypertrophic concha

At the 3rdtable, significant correlation can be seen between positive H1 receptor with hypertrophic concha caused by allergic rhinitis which *p* value = 0,001,OddsRasio = 30 and 95% CI = 5,833-154,29. it means that positive H1 receptor in hypertrophic concha caused by allergic rhinitis is 30 times more likely to cause hipertrophic concha than the negative H1 receptor.

Discussion

This research has been conducted since September 2012 to January 2014, and managed tocollect up to 73 patients. Fifteen (15) patients were exluded because ten(10) patients, from the result of skin prick test examination and specific IgE for house dust mite presented hypertrophic concha caused by allergic rhinitis but histophatologycal examination did not suggest signs of allergic rhinitis. In addition, skin prick test examination and specific IgE for house dust mite found non allergic rhinitis but histophatological examination found allergic rhinitis signs. Five samples, however, broke. So leaving only 58 patients as sample of this study, which consist of 29 patients with hypertrophic concha caused by allergic rhinitis.

Analysis result on data from this research presented Histamine 1 receptor expression contribute as risk factor hypertrophic concha caused by allergic rhinitis. Significant differenciation can be seen between positive histamin 1 receptor with negative histamine 1 receptor, with the value of *p* value: 0,001 (p<0,05); OR:30 and 95% CI:5,833-154,29. Histamine 1 receptor is most important mediator in allergic process, induced by activated link of phospoliphase C-generation inositol 1,4,5-triphosphate (Ins(1,4,5)P3) dan 1,2-diacyl Glycerol which can increase Ca²⁺ intraseluler.⁶Histamine can caused vasodilatation and increased vascular permeability and caused leaking at wall of vascular or endothelial lining. It can cause extravasation of plasma, so presented oedem and swelling in sinusoid. Histamine caused an increase in vasculary permeability because signaling efect histamine 1 receptor which contaction of F-actin fibrille on endothelial sikloskleton so that formed gap in venule post capilary and formed macromolecul extravasation. Chronic allergic inflamation exposure caused thickening epithelial, smooth muscle hypertrophic, goblet cell hyperplasia, fibrotic sub epithelial, plasma cel infiltration and change of vascullar structur formed neovascularitation which called airway remodeling. Change of nasal airway tissue especially found in nasal superficial and submucosal lining caused inferior turbinate became hypertrophic.^{7,8,9,10,11}

In hypertrophic concha caused by non allergic rhinitis, histamin did not contribute. Pathogenesis of hypertrophic concha caused by non allergic rhinitis suspect to resulted nasal hyperreactivity to non specific exposure which corellated with neurogenic inflamation mechanism with precipitatus factor which corellated with weather and iritation factor.^{12,13,14,15,16} Non specific exposure caused neuorogenic inflamation so that formed end nerve and airway epithelial damage. Sensory nerve fiber stimulated at both afferent nor efferent sensory end nerve, and then sensory nerve fiber produced neuropheptide such as P substance, calcitonin generelated peptide (CGRP), and A neurokinin contained in nerve fiber and parasimphatetic end nerve. This neuropheptide caused smooth muscle contraction, secretion of goblet cell mucous, plasma exudation from capillary so that formed change of nasal airway structur.¹⁶ Immunohistochemistry examination showed intensity of immunoreaktivitas of histamine 1 receptor clearer in hypertrophic concha caused by allergic depent of caused by non allergic.¹⁷Nakaya, Takeuchi, Kondo (2004), in their research reported location of histamine 1 receptor subtipe in nasal turbinate of allergic rhinitis patients by immunohistochemistry examination found at arteriole is 3+, vein and venule is 3+, cavernous sinus is 3+, nerve is 3+ whereas at epithelial is 2+ and at glan only 1+. However, different from this research, which was conducted do at hypertrophic concha caused by allergic rhinitis and non allergic rhinitis. This research, however, inidentical in histophatological between nasal turbinate in allergic rhinitis with hypertrophic concha caused by allergic rhinitis.

This research found that histamine 1 receptor contributed as risk factor to cause hypertrophic concha caused by allergic rhinitis, then it become consideration in management of allergic rhinitis to protect form hypertrophic concha by H1 antihistamin long time administration. Some antihistamins such as cerebastine, are active metabolite from ebastine (selective antagonist histamine of H1 receptor second generation) reported to have angiogenic potential by invitro research using Human Umbilical Vein Endothelial Cell and Human Pulmonary Artery Endothelial Cell and by invivo at Human Umbilical Vein Endothelial Cell assay.^{19,20} The research from Le (2013) reported histamine sinergictical on VEGF production can decrease with diphenhydramine (H1 receptor antagonist) adminitration but could not with cimetidine (H2 receptor antagonist).²¹

References

- 1. Maria PF., Cesare PG., Damiani V., Bellusi I., 2003.Treatment of inferior turbinate hypertrophy a randomized clinical trial. Ann OtolRhinol Laryngol;112:683-88
- 2. Quinn FB., Ryan MW., Reddy SS., 2003. Turbinate dysfunction: focus on the role of the inferior turbinates in nasal airway obstruction. Grand Rounds Presentation UTMB, Dept of Otolaryngol;1-11.
- 3. Nathan RA, Meltzer EO, Derebery J, Campbell UB, Stang PE, Corrao MA, et al, 2008. The prevalence of nasal symptoms attributed to allergies in the United States: Findings from the burden of rhinitis in an America survey. Allergy Asthma Proc. 29: 600-8.
- 4. Lei F, Zhu D, Sun J, Dong Z, 2010. Effects of minimal persistent inflamation on nasal mucosa of experimental allergic rhinitis. Am J Rhinol Allergy 24, e23-e28.
- 5. Dy M, Schneider E, 2004. Histamine-cytokine connection in immunity and hematopoiesis. Cytokine & Growth Factor Review 15, 393-410.
- Nakaya M, Takeuchi N, Kondo K, 2004. Immunohistochemical localization oh histamine receptor subtypes in human inferior turbinates. The Annals of Otology, Rhinology & Laryngology; 113, 7; ProQuest Medical Library, 552-7

- 7. Horak F, Stubner P, Zieglemayer R, Harris AG, 2002. Effect of deslortadine versus placebo on nasal airflow and subjective measure of nasal obstruction in subjects with grass pollen-induced allergic rhinitis in an allergen-exposure unit. J Allergy Clin Immunol: 109:956-61.
- 8. Passali D, Passali FM, Damiani V, Passali G, Bellussi L, 2003. Treatment of inferior turbinate hypertrophy: a randomized clinical trial. The Annals of otology, Rhinology & Laryngology; Aug 2003; 112, 8; ProQuest Medical Library, 683-8.
- 9. Elias JA, Lee CG, Zheng T, Ma B, Homer RJ, Zhu Z, 2003. New insights into the pathogenesis of asthma. J Clin Invest; 111:291-97.
- 10. Chawes BLK, Kreiner-Meller E, Bisgaard H, 2009. Objective assessments of allergic and nonallergic rhinitis in young children. Allergy 64:1547-53.
- 11. Shahid M, Tripathi T, Sobia F, Moin S, Siddiqui M, Khan RA, 2009. Histamine, histamine receptors, and their role in immunomodulation: An updated systematic review. The Open Immunology Journal, 2, 9-41.
- 12. Rijswijk VJB, Blom HM, Fokkens WJ, 2005. Idiophatic rhinitis, the ongoing quest. Allergy 60:1471-81.
- 13. Wheeler PW, Wheeler SF,2005. Vasomotor rhinitis. Am Fam Physician 72:1057-62.
- 14. Bousquet J, Khaltaev, N, Cruz AA, Denburg J, Fokkens W, Togias A, et al, 2008. Allergic rhinitisand its impact on asthma (ARIA) 2008 update (in collaboration with the World Health Organization, GA²LEN and AllerGen. Allergy,63 (Suppl. 86): 8-160.
- 15. Jacobs R, Lieberman P, Kent E, Silvey M, Locantore N, Philpot EE, 2009. Weather/temperatursensitive vasomotor rhinitis may be refractory to intranasal corticosteroid treatment. Allergy Asthma Proc 30:120-27.
- 16. Knipping S, Holzhausen HJ, Riederer A, 2009. Allergic and idiopathic rhinitis: an ultrastructural study. Ear Arch Otorhinolaryngology, 266: 1249-56.
- 17. Shirasaki H, Kanaizumi E, Seki N, Himi T, 2012. Localization and upregulation of the nasal histamine H1 receptor in perennial allergic rhinits. Mediators Inflamm:951316.
- Nakaya M, Takeuchi N, Kondo K, 2004. Immunohistochemical localization oh histamine receptor subtypes in human inferior turbinates. The Annals of Otology, Rhinology & Laryngology; 113, 7; ProQuest Medical Library, 552-7.\
- 19. De Luisi A, Mangialardi G, Ria R, Acuto G, Ribatti D, Vacca A, 2009. Anti-angiogenic activity of carebastine: A plausible mechanism affecting airway remodelling. Ear Respir J 34:958966.
- 20. Kubecova M, Kolostova K, Pinterova D, Kacprzak G, Bobek V, 2011. Cimetidine: An anticancer drug? Ear J Pharm Sci 42:439-44.
- Lu Q, Wang C, Pan R, Gao X, Wei Z, Xia Y, et al 2013. Histamine sinergistically promotes bFGFinduced angiogenesis by enhancing VEGF production via H1 receptor. J Cell Biochem, 114(5):1009-19.
